



# Giant parathyroid adenoma extending into the mediastinum: a case report.

# SL Thrower<sup>1</sup>, MZ Chen<sup>2</sup>, A Denley<sup>1</sup> and AB Johnson<sup>2</sup>

1.Department of Diabetes and Endocrinology, University Hospitals Bristol NHS Foundation Trust
2.Department of Diabetes and Endocrinology, North Bristol NHS Trust

#### Introduction

85% of cases of primary hyperparathyroidism are caused by a parathyroid adenoma<sup>1</sup>. These are usually small in size, in the range of 70mg to 1g. Those weighing more than 2g are classified as "giant adenomas"<sup>2</sup>. Few adenomas weighing more than 30g have been described in the literature. Here we present one such case, an example of one of the largest parathyroid adenomas ever reported.

# **Case Report**

A 52 year old female presenting with lethargy was found to have a corrected calcium of 3.15mmol/L with a parathyroid hormone of 122.5pmol/L. Imaging of the parathyroids was performed. Sestamibi scanning [figure 1] demonstrated a large area of high uptake, not typical of a parathyroid adenoma. Computed tomography [figure 2] revealed a mass, 9cm in maximum dimension, extending from the inferior pole of the right lobe of the thyroid to the right side of the mediastinum, and into the subcarinal area. Endobronchial ultrasound-guided transbronchial needle aspiration (EBUS-TBNA) of this mass showed acinar structures, morphology and phenotype favouring parathyroid adenoma. This was confirmed histologically after surgical removal of a large single parathyroid adenoma, weighing 92.7g, under the joint care of maxillofacial/cardiothoracic surgical teams. Bisphosphonate treatment was required to control calcium levels (which rose to 3.8mmol/L) pre-operatively. The patient experienced post-operative hypocalcaemia, requiring calcium infusion, high dose oral calcium supplementation and alphacalcidol treatment.

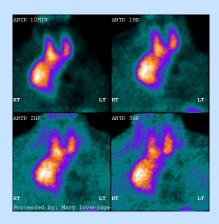

Figure 1: Sestamibi Scan



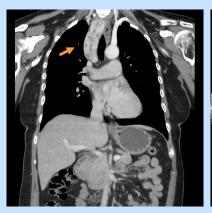

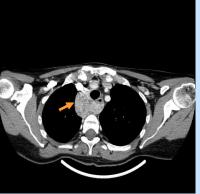

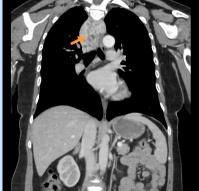

## **Discussion**

This case is one of the biggest giant parathyroid adenomas described, the largest described weighed 116g³. In general adenoma weight correlates with functional status of the gland³, only one case of a giant non-functioning adenoma has been reported⁴. Primary hyperparathyroidism is more common in women but there is relative male overrepresentation in cases of large adenoma³. Whilst malignancy does not appear to be more common in cases of giant parathyroid adenoma, such cases may represent a subset of parathyroid lesion with pronounced features of primary hyperparathyroidism and specific genomic aberrations³.

### References

- 1. DeLellis RA et al. Pathology and Genetics of the Tumours of Endocrine Organs, WHO Classification of Tumours. IARC Press; Lyon: 2004.
- 2. Meyer-Rochow GY et al. Can Giant Parathyroid Adenomas be safely removed by minimally invasive Parathyroidectomy. ANZ Journal of Surgery 2007;77:A23-A23(1).
- 3. Kammori M et al, Giant Mediastinal Cystic Parathyroid Adenoma . The Journal of Clinical Endocrinology & Metabolism, 2006;91(5):p1635-1636
- 4. Kiverniti E et al, Airway obstruction due to giant non-parathyroid hormone-producing parathyroid adenoma. Journal of Cancer Research and Therapeutics, 2008; 4(4): p197-199.