

lgG4-related Hashimoto's thyroiditis

An emerging variant of a well known disease

H. Luiz¹, D. Gonçalves², B. Pereira¹, T. da Silva¹, A. Veloza¹, C. Matos¹, I. Manita¹, M. Cordeiro¹, L. Raimundo¹, A. Oliveira², M. Brito² & J. Portugal¹

¹Department of Endocrinology and Diabetology, Garcia de Orta Hospital, Almada, Portugal

²Department of Anatomical Pathology, Garcia de Orta Hospital, Almada, Portugal

INTRODUCTION

IgG4-related Hashimoto's thyroiditis (HT) is a very recently reported entity, characterized by thyroid inflammation rich in IgG4-positive plasma cells associated with marked fibrosis. It may be part of the systemic IgG4-related sclerosing disease and is associated with younger age, lower female-male ratio, higher levels of thyroid autoantibodies, low echogenicity on ultrasound (US), rapid progress requiring surgery and more subclinical hypothyroidism, when compared with non-IgG4 HT.

CASE REPORT

Identification: 56-year-old Portuguese man

<u>Present illness</u>: Four-month history of progressive neck swelling, dysphagia, and weight loss of 7 kg

Past medical history and family diseases: unremarkable

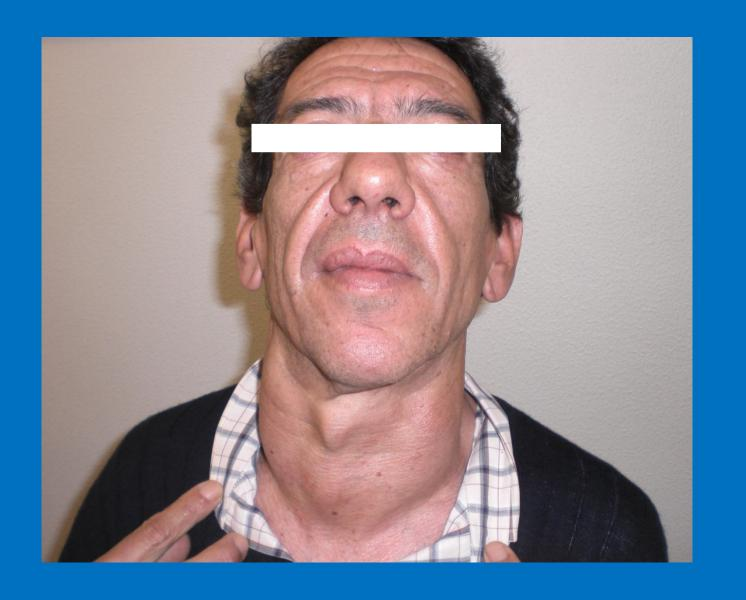

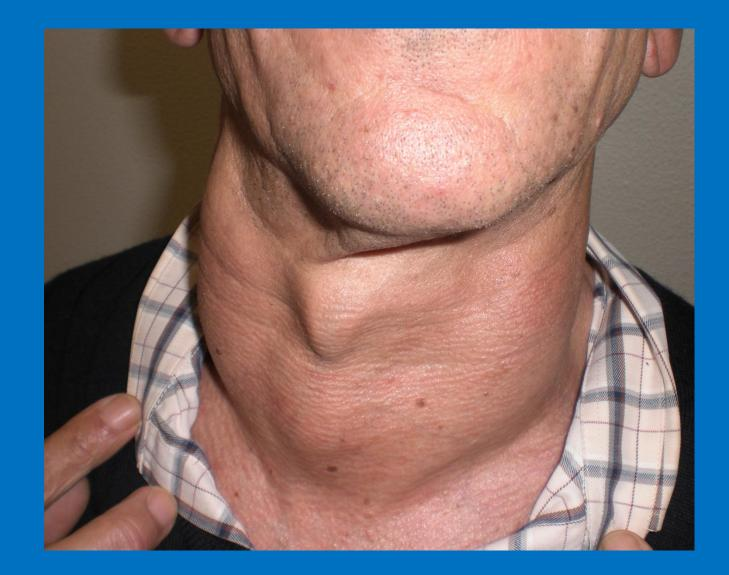

Cervical palpation: enlarged, hard and painless thyroid gland

<u>Laboratory testing</u>: ESR 81 mm/h (<31), CRP 8.2 mg/dL (<1), TSH 19 mIU/L (0.1-4), free T₄ 0.99 ng/dL (0.93-1.7), anti-Tg >4000 IU/mL (<40), anti-TPO >600 IU/mL (<35)

Cervical US: enlarged and heterogeneous thyroid gland, with a substernal component, both lobes with maximal dimension >10 cm and two hypoechoic nodules with 3.2 and 2.2 cm located on the isthmus and right lobe, respectively

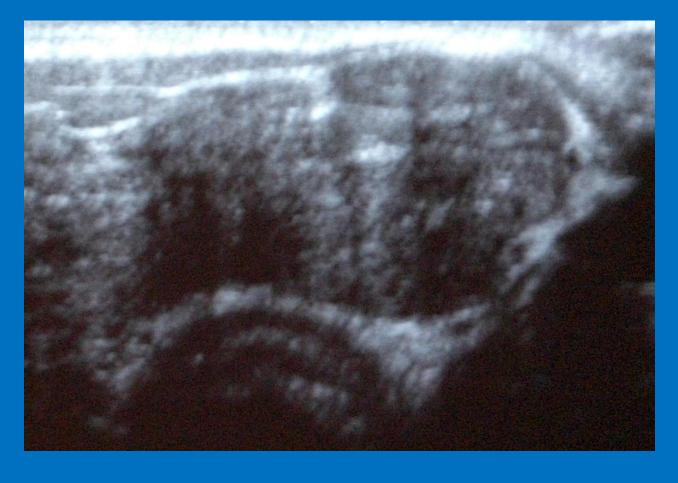

<u>Cervical CT</u>: thyroid gland with increased dimensions and a substernal component

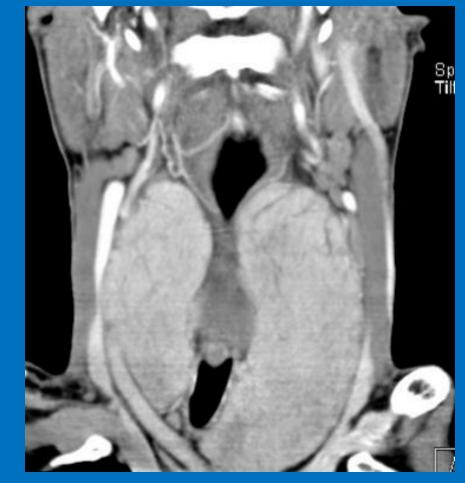

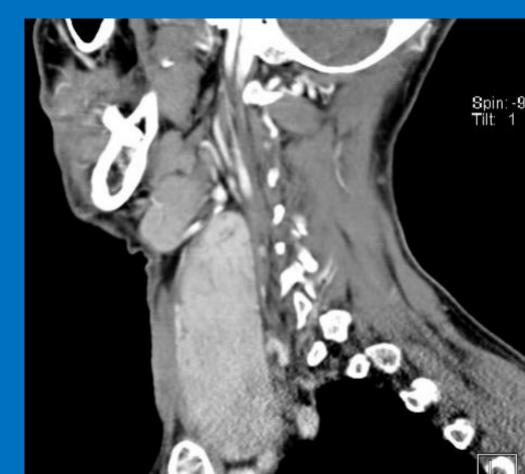

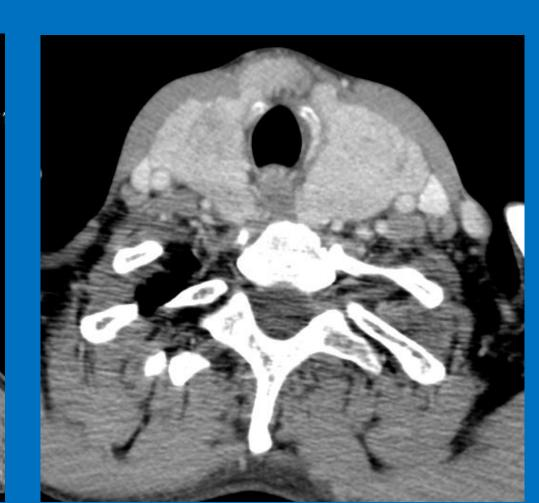

US-guided fine needle aspiration cytology of both nodules: lymphocytic thyroiditis

Treatment: total thyroidectomy
No surgical complications

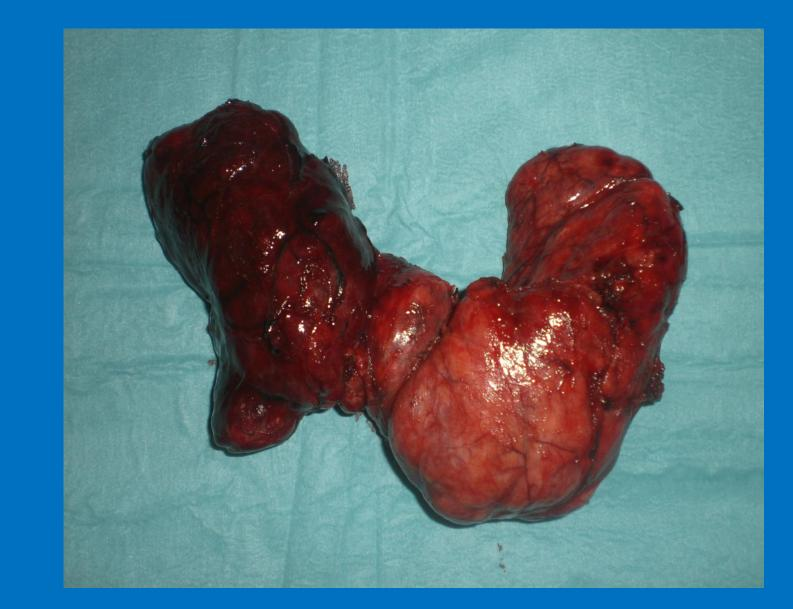

Weight: 284 g

Right lobe: 10 x 6 x 4.5 cm Left lobe: 12 x 6 x 6 cm

Hard consistency

<u>Histological findings</u>: lymphoplasmacytic infiltration, lymphoid follicles with germinal centers and marked fibrosis limited within the thyroid capsule. Increased number of IgG4-positive plasma cells (> 50 cells/high-power field)

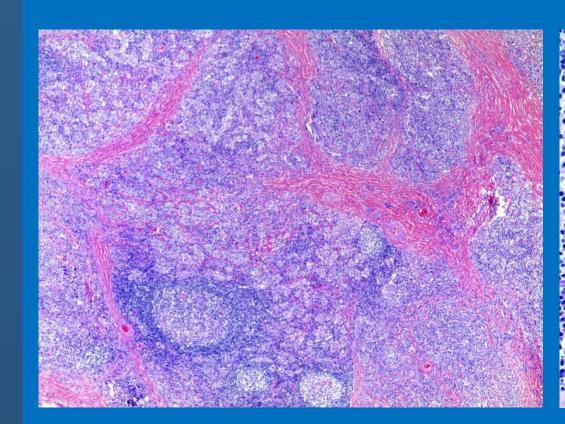

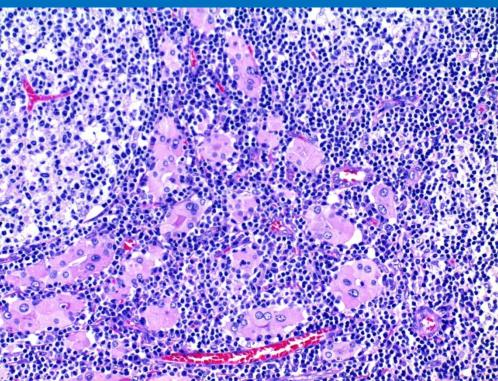

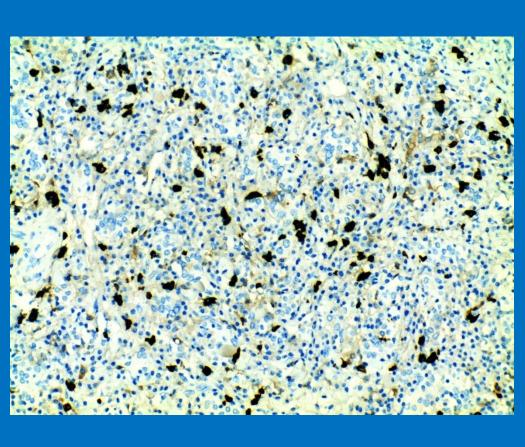

hematoxylin/eosin

hematoxylin/eosin

IgG4 immunostaining

Follow-up: one month after surgery, serum IgG4 concentration high-normal, 165 mg/dL (3-201)

Symptoms relief and reduction in laboratory inflammatory parameters
Thyroid function controlled with Levothyroxine 137 µg/day

ESR 20 mm/h, TSH 2.9 mIU/L, free T₄ 1.2 ng/dL, anti-TPO >600 IU/mL

CONCLUSIONS

We report a typical case of IgG4-related HT. The presentation form suggested the diagnosis, which was confirmed based on histological data. Our case highlights this new variant of the well known HT, and helps physicians in recognizing its main clinical features.

REFERENCES