Diabetes Mellitus: The unusual complication of parathyroidectomy

N Othonos¹, S Ayre¹, R Nair¹, V Patel^{1,2}, P Saravanan^{1,2}

¹Academic department of Diabetes and Endocrinology, George Eliot Hospital, Nuneaton, UK

²Division of Metabolic and Vascular Health, Warwick Medical School, University of Warwick, Coventry, UK





INTRODUCTION

hyperparathyroidism Hypercalcaemia primary are associated with increased insulin resistance and hyperinsulinaemia. There have been several case reports showing that glycaemic control was improved in patients with both type 1 and type 2 diabetes mellitus following parathyroidectomy. However, hyperglycaemia or diabetes following parathyroidectomy has only been reported once in the literature.

CASE REPORT

A 64 year old female presented to the acute medical take with hypercalcaemia. She had a three weeks history of polyuria, polydipsia, constipation, intermittent abdominal pain and feeling depressed. She also reported weight loss of 3.5Kg over the previous six months. She denied symptoms of dysphagia, dyspnoea, haemoptysis, haematemesis or malaena.

Her past medical history included anaemia, ischaemic heart disease, chronic obstructive pulmonary disease and uterine prolapse. She was an ex-smoker with 45 pack-year history. She drank 10 units of alcohol.

On clinical examination she was found to be clinically dehydrated but was otherwise unremarkable.

Investigations revealed:

Corrected Calcium	3.35mmol/1
Parathyroid hormone	28.9pmol/1
Vitamin D	39.4ug/1
Random glucose	6.9mmol/1
Na	138mmol/1
K	4.2mmol/1
Ur	5.5mmol/1
Cr	63umol/l

Parathyroid sestamibi scan showed focal uptake in the inferior left thyroid lobe (Figure 1).

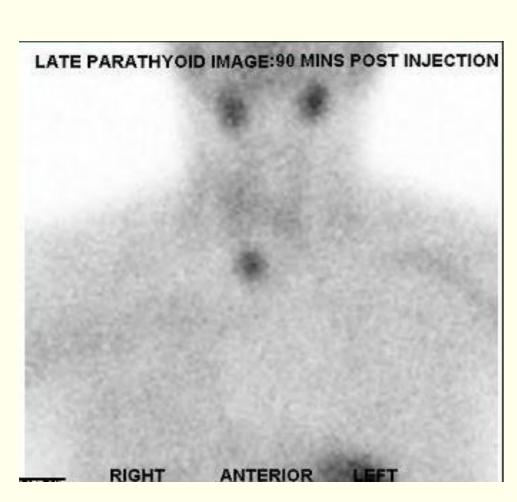

Figure 1. Parathyroid sestamibi scan showing focal uptake in the inferior left thyroid lobe.

CASE REPORT

initial The diagnosis made primary hyperparathyroidism. However, the biopsy following the parathyroidectomy showed a likely parathyroid carcinoma.

Two months later, her symptoms of polyuria and polydipsia returned. At this time the calcium (2.49mmol/l) and PTH levels (2.6pmol/l) were normal. However, her blood glucose level was 49.1mmol/l with an of HbA_{1c} 145mmol/mol. Her BMI was 23Kg/m². She was consequently started on insulin; basal bolus regime. Though the patient did not have any symptoms or signs of pancreatitis, this was suspected as a cause of Diabetes. Subsequent investigations including CT scan were normal.

Four months after, her insulin requirements decreased dramatically (Novorapid 2 units BD and Glargine 4 units; HbA_{1c}: 46mmol/mol) and was stopped.

Subsequently, after ten months she was still off insulin with an HbA_{1c} of 43mmol/mol.

CONCLUSION

As mentioned previously, it is known that both high parathyroid hormone and hypercalcaemia can increase insulin resistance resulting in compensatory hyperinsulinaemia. Transient reduction in insulin secretion has been demonstrated in post-parathyroidectomy patients, however onset of insulin requiring diabetes has only been reported in once in the literature.

Our patient clearly demonstrates the relative insulin deficiency following parathyroidectomy resulting in diabetes mellitus. It is possible that this was triggered by transient impairment of pancreatic beta cell function. The association between calcium, parathyroid hormone and insulin has been well demonstrated however the mechanism of association is still uncertain.

REFERENCES

1. Yasuda K, Hurukawa Y, Okuyama M, Kikuchi M, Yoshinaga K. Glucose tolerance and insulin secretion in patients with parathyroid disorders. Effect of serum calcium on insulin release. N Engl J Med. 1975 Mar 6;292(10):501-4. 2. Prager R, Kovarik J, Schernthaner G, Woloszczuk W, Willvonseder R. Peripheral insulin resistance in primary

hyperparathyroidism. Metabolism. 1983 Aug;32(8):800-5. 3. Kumar S, Olukoga AO, Gordon C, Mawer EB, France M, Hosker JP, Davies M, Boulton AJ.

Impaired glucose tolerance and insulin insensitivity in primary hyperparathyroidism. Clin Endocrinol (Oxf). 1994 Jan;40(1):47-53.

4. Ljunghall S, Palmér M, Akerström G, Wide L. Diabetes mellitus, glucose tolerance and insulin response to glucose in patients with primary hyperparathyroidism before and after parathyroidectomy. Eur J Clin Invest. 1983 Oct;13(5):373-7 5. Taylor WH, Khaleeli AA. Coincident diabetes mellitus and primary hyperparathyroidism. Diabetes Metab Res Rev. 2001 May-Jun;17(3):175-80.

6. Akgun S, Ertel NH. Hyperparathyroidism and coexisting diabetes mellitus. Altered carbohydrate metabolism. Arch Intern Med. 1978 Oct;138(10):1500-2.

7. Dor P. Hyperparathyroidism caused by parathyroid adenoma. Parathyroidectomy. Appearance of postoperative duodenal ulcers and diabetes. Acta Chir Belg. 1959 Sep;58:547-57.