

OUTCOME OF INSULINOMAS DIAGNOSED IN A TERTIARY ENDOCRINE CENTER

R.A. Trifanescu^{1,2,*}, I. Baciu^{1,2}, M. Gheorghiu^{1,2}, A. Dumitrascu², C. Poiana^{1,2}

¹ Dept. of Endocrinology, "Carol Davila" University of Medicine and Pharmacy, ² "C.I. Parhon" National Institute of Endocrinology, Bucharest, Romania

BACKGROUND: Insulinomas, the most common functional neuroendocrine tumours of the pancreas, are usually sporadic, benign and solitary.

AIMS: To assess biochemical data, localization and treatment outcome of insulinomas diagnosed in a tertiary endocrine center.

PATIENTS and METHODS:

- > 25 patients (14 F/11 M), aged 49.1±14.1 years, diagnosed with insulinoma between 2000-2014 were retrospectively reviewed. Average body mass index = 30.4 ± 7.5 kg/m².
- 72-hour supervised fast was used for diagnosis of insulinoma (plasma glucose <40 mg/dL with simultaneous insulin level >6 μIU/mL).
- > computed tomography (CT), magnetic resonance imaging, endoscopic ultrasonography and intra-operative ultrasonography were performed for tumour localization.

RESULTS: Median duration of hyperinsulinemia= 2 years;

Sporadic insulinomas: 23 patients (92%); MEN 1 syndrome: 2 patients (8%);

Hepatic metastases: 2 patients (8%).

Table 1. Biochemical and hormonal data during 72-hour fast

	Value	Percentiles (25 th ; 75 th)
Median duration (hours) to nadir glucose	8	4.25; 12.25
Glucose nadir (mg/dL)	30.9 ± 7.1	26.8;36.2
Median insulinemia (µIU/mL) during nadir glucose	28	15.2;67.2
Mean C peptide (ng/mL) during nadir glucose	2.6 ± 1.8	1.9;3.5

Figure 1. Preoperative localization of insulinoma (n= 21 out of 25)

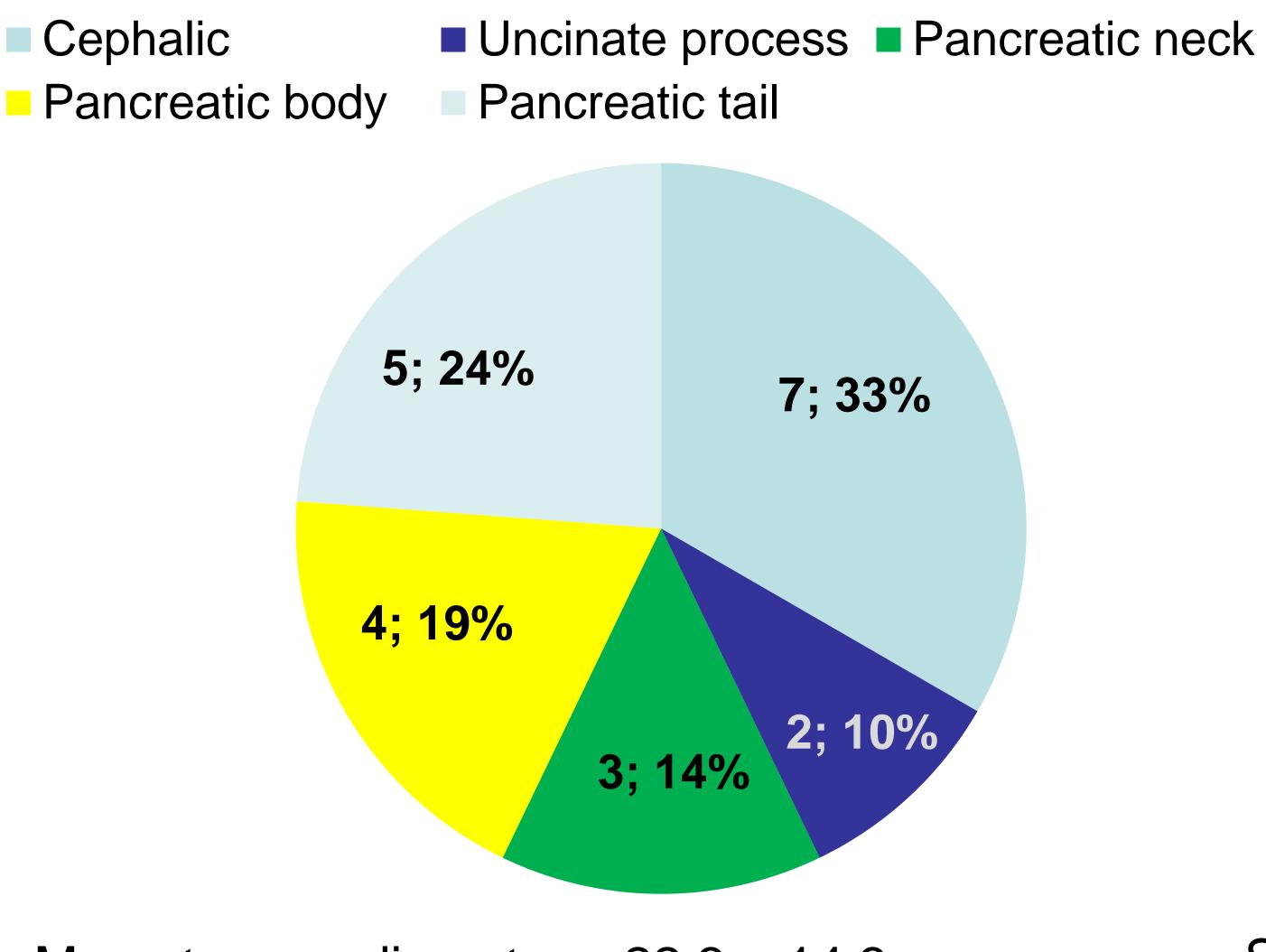

Mean tumour diameters: 22.3 ± 14.3 mm Intraoperative ultrasound localization was necessary in 4 cases.

Figure 2. Therapeutic outcome

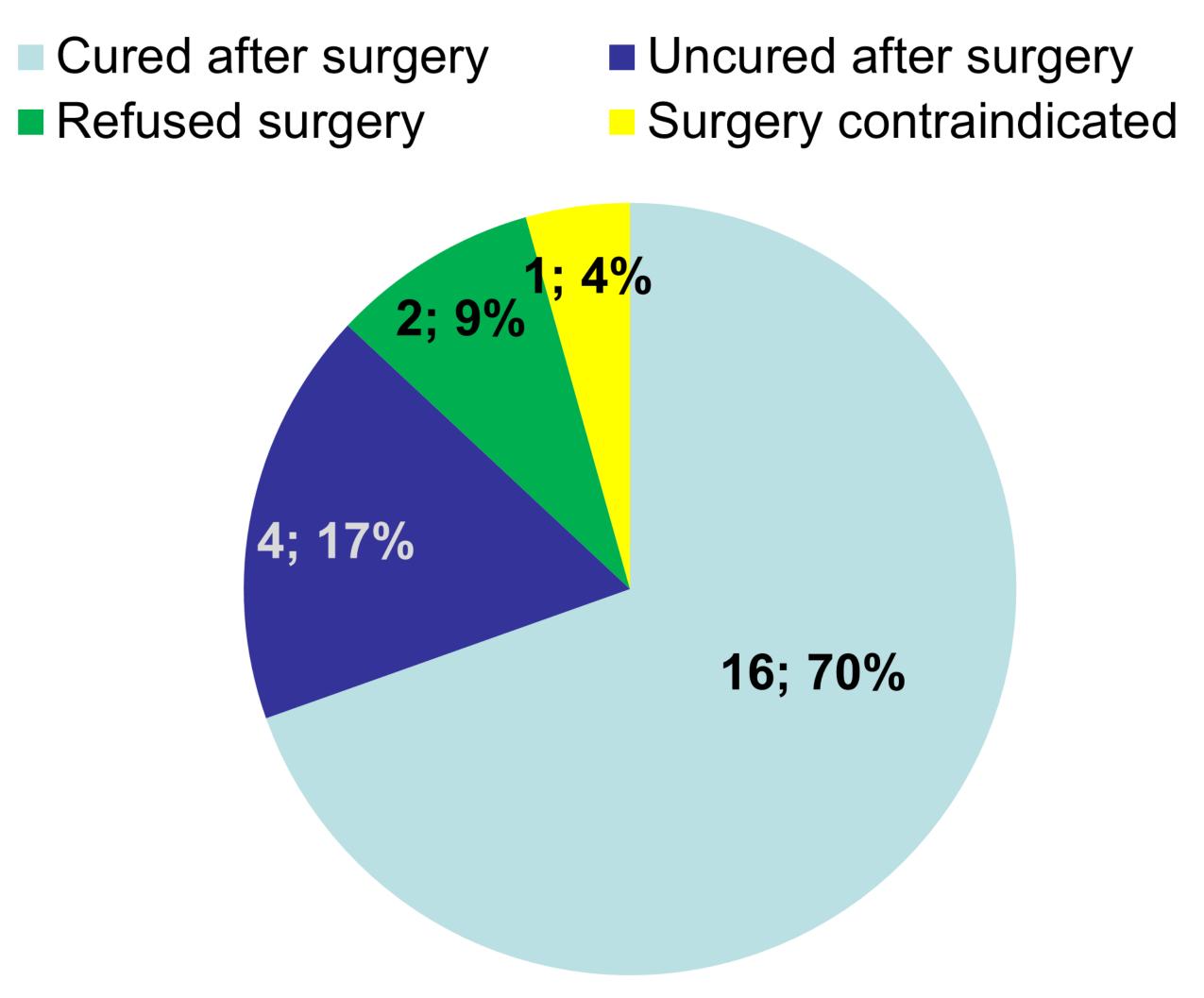

Surgery: enucleation / cephalic duodenopancreatectomy /distal pancreatectomy);

Medical treatment (diazoxide 200-300 mg/day or somatostatin analogues) were used in non-cured patients to control hypoglycemia.

CONCLUSION: Partial pancreatectomy or enucleation provided a good cure rate in patients with pre-operative localized insulinomas.