

Multiple endocrine paraneoplastic syndromes in a patient with lung malignancy

A. Lewis, I. Malik, C. Dang, K. Cheer

Pridein Pennine

Quality-Driven Responsible Compassionate

Case Report – Initial Presentation

A 58 year old lady was seen by endocrinology with symptomatic hyponatraemia (Serum Na⁺ 112mmol/L). She had chest pain, dyspnoea, lethargy, nausea and weight loss.

Past medical history included ischaemic heart disease, ischaemic stroke and chronic obstructive pulmonary disease. She had no allergies and took Aspirin, Dipyridamole, Bisoprolol, Nicorandil and Simvastatin. She smoked 20 cigarettes per day and was mobile only short distances.

Clinical examination was unremarkable and she was haemodynamically stable and clinically euvolaemic. Laboratory results (full blood count, electrolytes, troponin, liver function tests) were unremarkable aside from her hyponatraemia. Her chest x-ray was normal (Fig 1A). She was investigated for hyponatraemia and diagnosed with the syndrome of inappropriate anti-diuretic hormone (SIADH) [Box 1].

Box 1 – Initial investigations

Figure 1

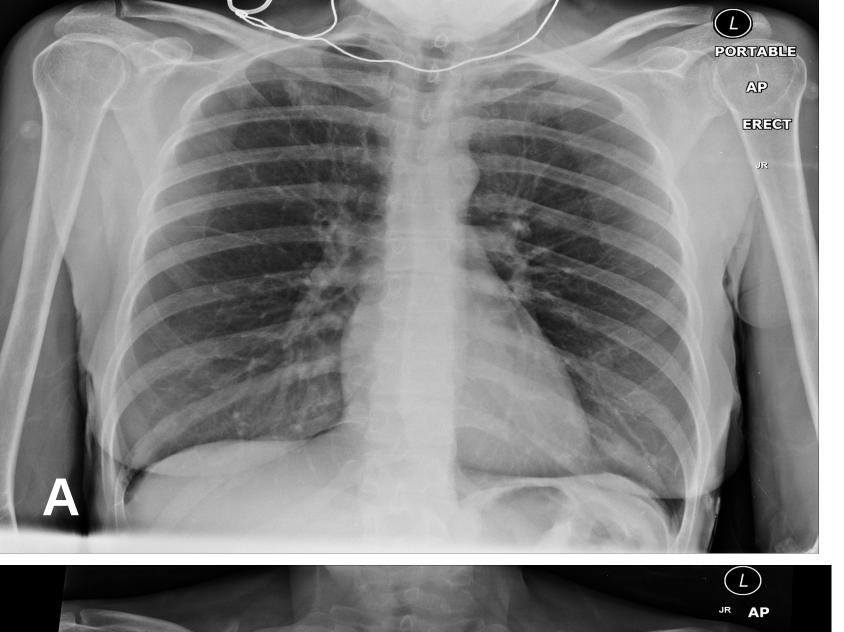

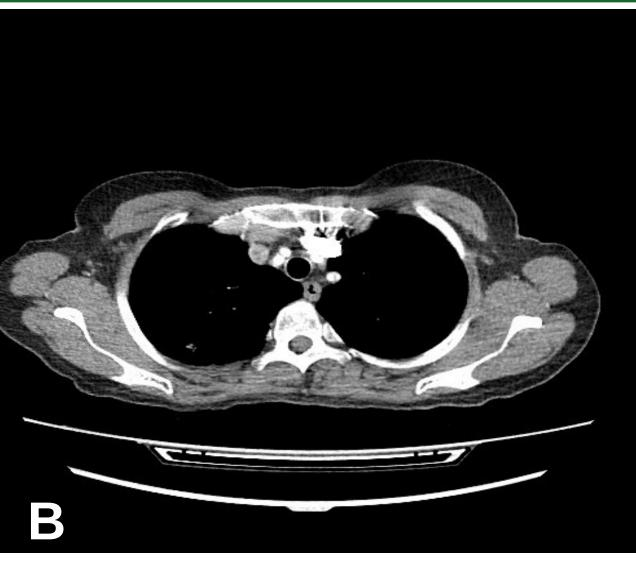

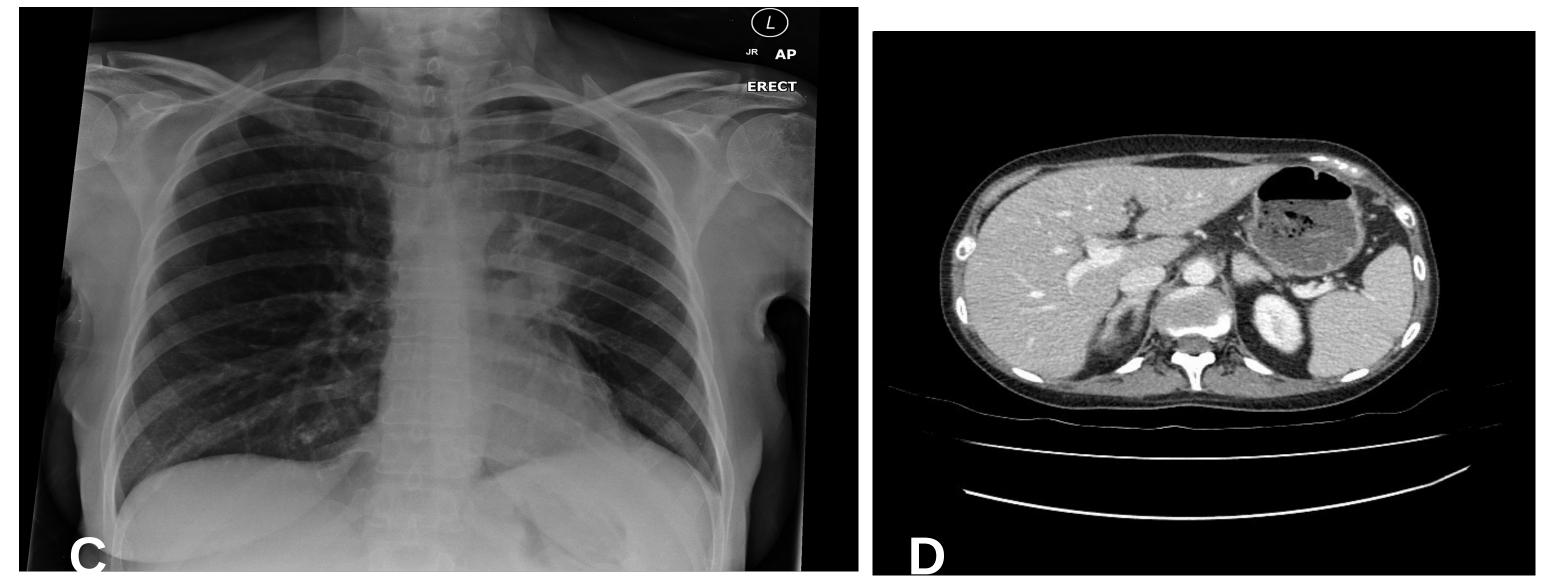

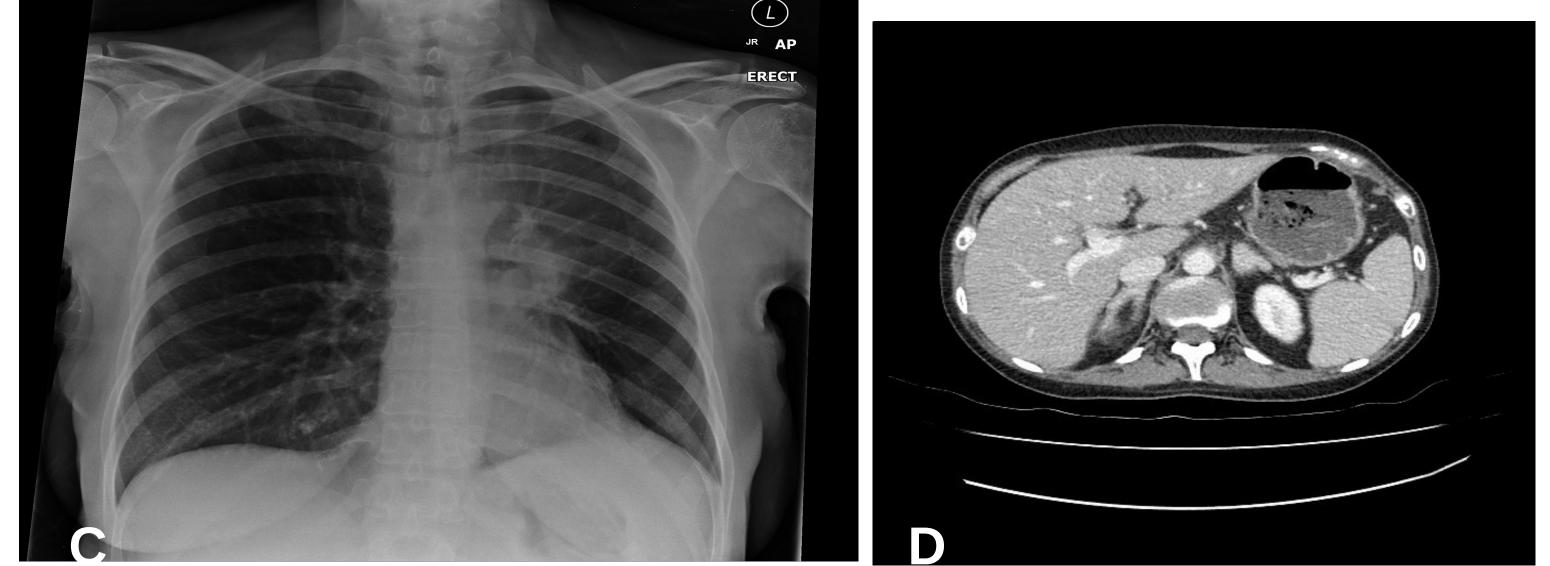

Serum Na⁺ (136-145 mmol/L)	112	Urine Na⁺ (mmol/L)	158
Serum Osmolality (275-295 mOsm/kg)	247	Urine Osmolality (mOsm/kg)	669
Short Synacthen (nmol/L)	Cortisol 305 \rightarrow 715 \rightarrow 835		
TSH (0.4-5.0 mu/L)	0.71		

Case Report – Subsequent Events

6 months after initial presentation she had new oral ulceration, worsening lethargy and nausea. Bloods showed sodium of 136 mmol/L, potassium of 3.2 mmol/L and thrombocytopoenia (36 * 10⁹/L).

Despite supplementation, her potassium dropped and she was admitted for parenteral potassium. Repeat chest x-ray showed a left hilar mass (Fig 1C). A blood film showed a leucoerythroblastic picture in keeping with marrow infiltration. A CT scan confirmed the left hilar mass with upper lobe collapse, unchanged appearances of the right upper lobe nodule and bilateral adrenal metastases (Fig 1D).

Random cortisol on admission was 2548nmol/L. Despite 16mg dexamethasone prescribed by the admission team subsequent testing showed a cortisol of 3107 nmol/L and paired ACTH 561 (0 – 46 ng/L) in keeping with ectopic Cushing's syndrome.

Day	Sodium mmol/l
1	112
3	120
6	111
7	117
10	121
11	

Other Events

Fluid restriction 1 Litre / day

Started demeclocycline 150mg BD

US Abdomen - R adnexal cyst, benign appearance

OGD showed gastritis, started ranitidine

Ranitidine changed to omeprazole (ongoing nausea)

CT Thorax / Abdomen / Pelvis - Right apical lung nodularity (Fig 1B), emphysema, right adnexal cyst and no lymphadenopathy.

CT Head - old infarct, no acute pathology Demclocycline stopped, tolvaptan 7.5mg stat dose

12	135	Acute drop in eGFR (76→42 ml/min) - tolvaptan ceased
13	129	Demclocycline 300mg BD restarted
14	127	Demclocycline increased to 300mg TDS
15	120	Demeclocycline increased to 300mg QDS
18	124	Stopped demeclocycline, restarted tolvaptan 7.5mg daily
20	129	Discharged on tolvaptan 7.5mg alternate days - eGFR 56 ml/min

Case Report – Follow up

Following discharge she was seen regularly in the endocrine clinic and multidisciplinary input was obtained.

Gynaecological investigation revealed simple ovarian cysts and no sinister pathology. The respiratory MDT felt the right upper lobe nodularity was inflammatory and organised a repeat CT scan for 3 months time.

Over 2 months her tolvaptan dose was titrated to maintain her serum sodium within normal limits

Day Sodium mmol/l

Other Events

The bone marrow biopsy subsequently confirmed small cell carcinoma. The patient unfortunately deteriorated rapidly and was provided with best supportive care.

Discussion

Paraneoplastic endocrine syndromes are commonly associated with malignancy, particularly small cell carcinoma. 10-45% patients with small cell lung cancer will develop SIADH.¹ Clinically apparent Cushing's syndrome is less common and the simultaneous presence of SIADH and ectopic ACTH is rarely reported, with only 6 cases described in the literature.^{2,3}

Hyponatraemia occurs frequently in hospitalised patients and is often underinvestigated.⁴ Humayan et al demonstrated that hyponatraemia due to any cause but responsive only to tolvaptan was associated with increased mortality. 60% of patients had a malignancy and 90% of these malignancies were undiagnosed at presentation.⁵ Prompt investigation of hyponatraemia may yield the opportunity for early diagnosis of malignancy.

Despite extensive investigation this lady re-presented with widespread metastatic disease. This case illustrates that SIADH may precede a cancer diagnosis highlighting the importance of exhaustive investigations and close follow-up in patients with resistant hyponatraemia, especially when responsive only to vasopressin receptor antagonists. It also highlights that multiple paraneoplastic endocrine syndromes may co-exist potentially leading to a mixed biochemical picture.

88	121
92	127
95	
102	138
105	143
133	122

Individualised funding request (IFR) for tolvaptan rejected. Re-admitted and started demeclocycline 300mg TDS Increased demeclocycline 300mg QDS and discharged from hospital Repeat CT Thorax - no change in nodule and deemed to be inflammatory Acute kidney injury (eGFR 23), re-admitted, demeclocycline stopped, rehydrated cautiously

eGFR improved to 43 and currently off all treatment. Discharged from hospital.

Repeat IFR accepted, seen in endocrine clinic and restarted tolvaptan 7.5mg alternate days

References

- Raftopoulos H. Diagnosis and management of hyponatremia in cancer patients. Support Care Cancer. 2007;15:1341-1347
- Mussig K. Syndrome of inappropriate antidiuretic hormone secretion and ectopic ACTH production in small cell lung carcinoma. Lung Cancer. 2007 Jul;57(1):120-2. Epub 2007 Apr 5
- Pierce ST. Small cell carcinoma with two paraendocrine syndromes. Cancer. 3. 1992 May 1;69(9):2258-61.
- Tzoulis P. Multicentre study of investigation and management of inpatient 4. hyponatraemia in the UK. Postgrad Med J 2014;90:694-698
- Humayun M. Long-term follow-up of patients treated with tolvaptan for resistant 5. hyponatraemia. Endocrine Abstracts (2014) 34 P84