

**CAMPUS INNENSTADT** 

MEDIZINISCHE KLINIK & POLIKLINIK IV - ENDOKRINOLOGIE DIREKTOR: PROF. DR. REINCKE

# Ectopic prolactin-secreting adenoma at the pituitary stalk

## Katharina Schilbach & Jochen Schopohl

## Medizinische Klinik und Poliklinik IV, Klinikum der Universität München, Ziemssenstr. 1, 80336 München, Germany

#### Introduction

Prolactin-secreting pituitary adenomas are the most common hormone-secreting pituitary tumors. Around 90 percent of the tumors are benign intrasellar microadenomas. The remaining cases are benign macroadenomas and in rare cases malignant prolactinomas. Very rarely benign prolactinomas are located outside the sella; in most of these cases the tumors are located in the sphenoidal sinus.

#### **Medical history**

Here we report a 35-year-old woman who presented with secondary amenorrhoea and galactorrhoea. Initial laboratory testing revealed hyperprolactinemia between 1100 and 1600  $\mu$ U/ml and hypogonadotropic hypogonadism without further anterior or posterior pituitary insufficiency. MRI showed normal intrasellar structures, but a mass (5 x 6 x 5 mm) at the pituitary stalk just below the optic chiasm. Further investigations did not show any evidence of underlying systemic disorder or malignancy (for test results see *Table 1 & 2*).

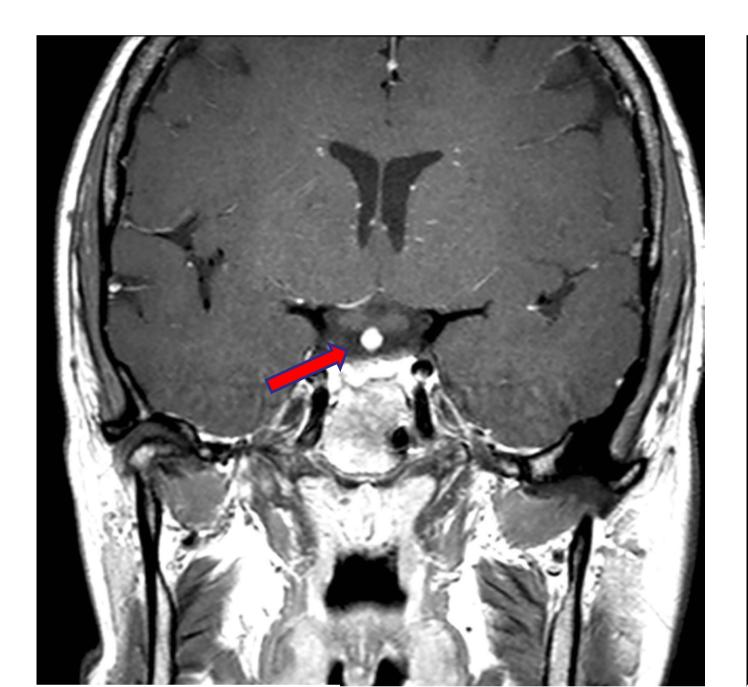

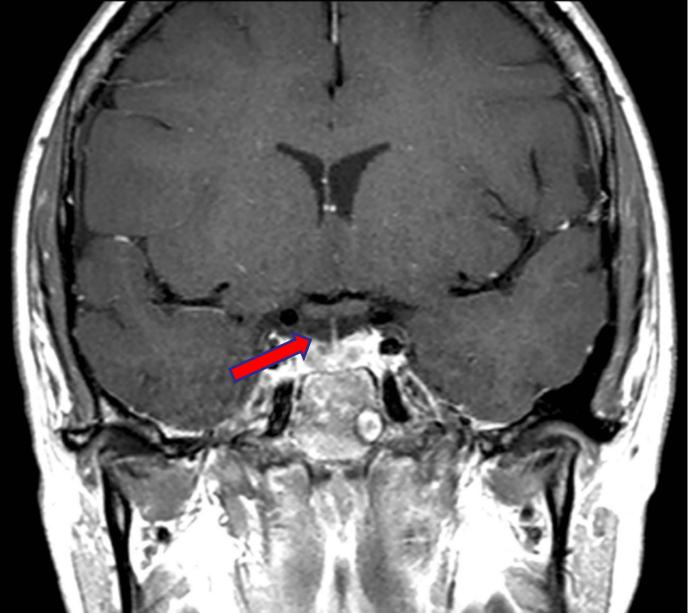

Dec 2014 Aug 2015

pituitary stalk (5 x 6 x 5 mm). August 2015: normal pituitary stalk.

MRI scan: December 2014: a contrast-enhanced spherical mass is visible at the

Figure 1: prolactin level

Endocrinological work up					
	Dec 2014	ref range	unit		
prolactin	1105	30-500	μU/mI		
hGH	0,93	-	ng/ml		
IGF-I	109	69-227	ng/ml		
estradiol	18,3	-	pg/ml		
LH	0,1	-	U/I		
FSH	2	_	U/I		
TSH	0,36	0,3-4,0	μU/mI		
fT4	0,98	0,8-1,8	ng/dl		
fT3	2,42	2,3-4,3	pg/ml		

Immunological work up					
pathological findings: ANA Ab: 1:1600					
normal values:	AFP, ß-HCG, ACE, ANAs, ENAs, dsDNA, proteinase 3 Ab, C3 & C4, TPOAb, TgAb				

Table 2: laboratory results

diagnostic procedure	result
abdominal ultrasound	- normal
pulmonary function test	<ul> <li>mild airway obstruction</li> <li>fully reversible after ß2-mimetic therapy</li> <li>no impairment of diffusion</li> </ul>
CT thorax scan	- normal mediastinal lymph nodes

*Table 1*: diagnostic procedures

### **Therapy**

Stereotactic biopsy was discussed, but not performed, due to the risk of severe side effects. Considering the most likely differential diagnosis of an inflammatory process such as hypophysitis or sarcoidosis (hyperprolactinemia due to compression of the pituitary stalk), the patient was treated with glucocorticoids for 5 months, which did not have any effect on the stalk mass or the laboratory findings. Treatment was then switched to low-dose cabergoline and 8 weeks later prolactin levels were normalized (see *Figure 1)*; the tumor was no longer visible on the follow-up MRI scan and the patient had a regular menstrual cycle again. Those findings were still present in a recent check-up (May 2016).

### Conclusion

Due to the course of the disease under the different pharmacological treatments, we diagnosed an ectopic microprolactinoma of the pituitary stalk, a rare entity which has been described twice so far. This case suggests that in patients with stalk lesions of unknown aetiology and hyperprolactinemia, dopamine-agonistic therapy should be considered before initiating invasive diagnostic procedures.







