A rare metabolic case presenting to Ophthalmology Chis

Mavin Macauley, Nimantha De-Alwis, Ashwin Joshi Sunderland Royal Hospital email: mavinm@doctors.org.uk

Introduction

Homocysteinuria is rare autosomal recessive disorder of methionine metabolism involving the transsulfuration or methylation pathway in methionine metabolism



- 25 years old female presented with rapid onset of loss of vision on both eyes
- Background history: well-controlled epilepsy, normal mental and physical development

Incidence: 1 in 250,000

Deficiencies of 3 enzymes namely methylene tetrahydrofolate reductase, methycobalamin synthase and cystathionin B-synthase lead to the accumulation of homocysteine and its metabolites

Clinical features: marfanoid habitus, downward lens dislocation, myopia, seizures, flush on checks

Main complication: thromboembolism, others include osteoporosis and short sightedness

Treatment: low protein diet, Pyridoxine (vitamin B6), Betaine Vitamin B12 and risk management for thromboembolism

- Family history: nothing of significant; no History of Marfan's Syndrome
- Examination: systemic review was unremarkable, clinically euthyroid and eu-adrenal. She had high arched palate with no other stigmata of Marfan's Syndrome
- Occular examination: Inferior lens dislocation in both eyes

Investigations

Laboratory Investigation

Routine Haematology – normal Routine Biochemistry – normal Vitamin B12 = 152mg/L (191-663) Urine homocysteine = 524.5umol/L (2-14.2)

Imaging

CT angiogram - normal aortic root dimension

Echo – normal

Genetic Test results

Heterozygous pathogenic mutation on the Cystathionin B synthase (CBS) gene c.833T>C; p1278T.

Plasma homocysteine = 237.9 & 254.5umol/L(0-16)

ECG - normal

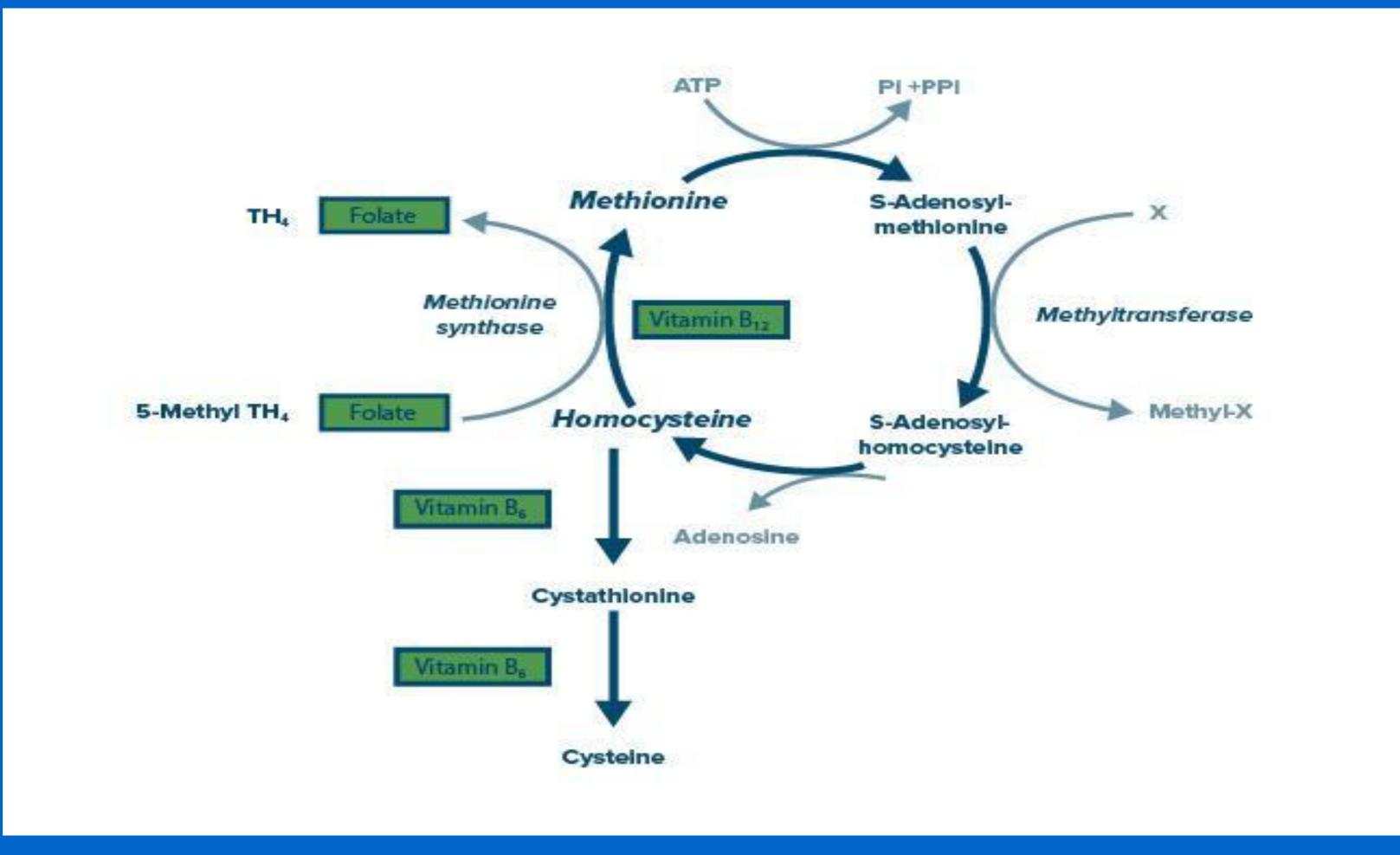





- Low protein diet
- Pyridoxine 100mg TDS (titrate to response)
- Folic acid supplementation
- Vitamin B12
- Referral to Ophthalmology for: Vitrectomy, lensectomy and right intra-occular lens implant
- Consider Betaine: promotes conversion of homocysteine back to methionine
- Although visual disturbances have been described as a complication in thyroid eye disease, it can present in other metabolic conditions
- The risk of thromboembolism is increased in Homocysteinuria; therefore prompt diagnosis and treatment is essential especially in younger patients <30 years
- Female patient should be counselled for the increase risk of thromboembolism with pregnancy
- Rare metabolic conditions should be considered in patients with visual problems



