

# Recurrent Lymphocytic Hypophysitis during Two Pregnancies: A Very Rare Care



### JS Chandan<sup>1,2,3</sup>, N Gittoes<sup>1,2,3</sup>, A Toogood<sup>2,3</sup>, N Karavitaki<sup>1,2,3</sup>

<sup>1</sup>Institute of Metabolism and Systems Research, College of Medical and Dental Sciences, University of Birmingham, B15 2TT, Birm ingham, UK <sup>2</sup>Centre for Endocrinology, Diabetes and Metabolism, Birmingham Health Partners, Birmingham, B15 2TH, UK <sup>3</sup>Department of Endocrinology, Queen Elizabeth Hospital, University Hospitals Birmingham NHS Foundation Trust, Birmingham, B15 2TH, UK

## 1<sup>st</sup> Presentation July 2003

- PC: 25 y/o Afro-Caribbean woman presented in July 2003 with a 6/52 history of headache and a 2/52 history of visual deterioration whilst 38/52 pregnant.
- PMHX: Nulligravida, Appendectomy 1986 and Iron Deficiency Anaemia.
- Investigations: Formal vision testing demonstrated bi-temporal hemianopia. Pituitary MRI revealed a sellar mass with suprasellar extension into the chiasm. Initial blood tests showed secondary hypothyroidism.
- Treatment: She was started on hydrocortisone, total dose 20mg daily and had an induction of labour delivering a healthy boy. Following delivery she had an urgent trans-sphenoidal removal of the mass; pathology was consistent with Lymphocytic Hypophysitis (LyH).
- Post-Treatment: Post-operatively, she made good recovery with marked visual improvement. Short synacthen test was normal and she was breastfeeding. A follow up pituitary MRI (November/2003) revealed a small amount of tissue within an enlarged fossa with no significant suprasellar extension.

# 2<sup>nd</sup> Presentation April 2004

- PC: In January 2004, she conceived again and at the 14<sup>th</sup> week of pregnancy she was experiencing increasingly generalised headaches and bilateral visual disturbance.
- Investigations: A repeat pituitary MRI showed a bulky pituitary with a recurrence of swelling elevating the chiasm. Her visual fields once again presented with bi-temporal field defects. She had normal thyroid function.
- Treatment: Restarted on hydrocortisone (final dose: 30 mg am, 15 mg pm). In the subsequent weeks, she had close visual monitoring and no further deterioration was detected.
- Post-Treatment: In September 2004, she delivered a healthy boy. Post-partum, her vision returned to normal and follow-up imaging showed gradual resolution of the LyH. Her periods returned and adequate ACTH reserve was confirmed.
- How she is today: She had no further pregnancies. In her latest follow-up December 2016, she is on levothyroxine and GH replacement. No further recurrence of LyH was detected.

### Investigations

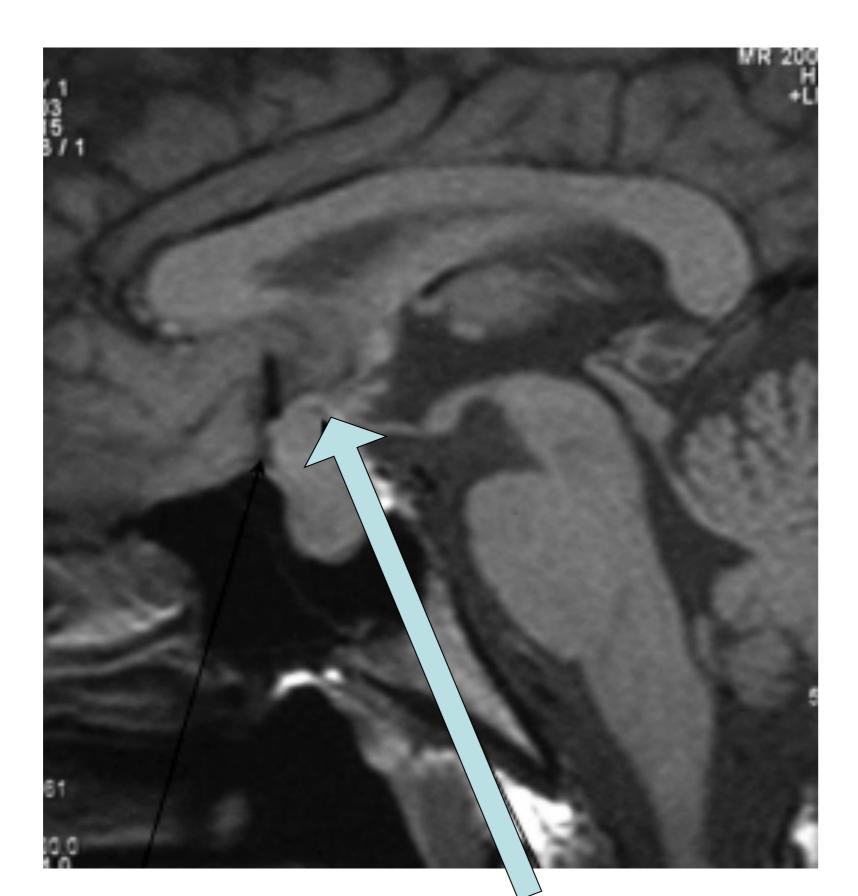

July 2003 MRI demonstrated a pituitary mass with suprasellar extension, compressing the chiasm

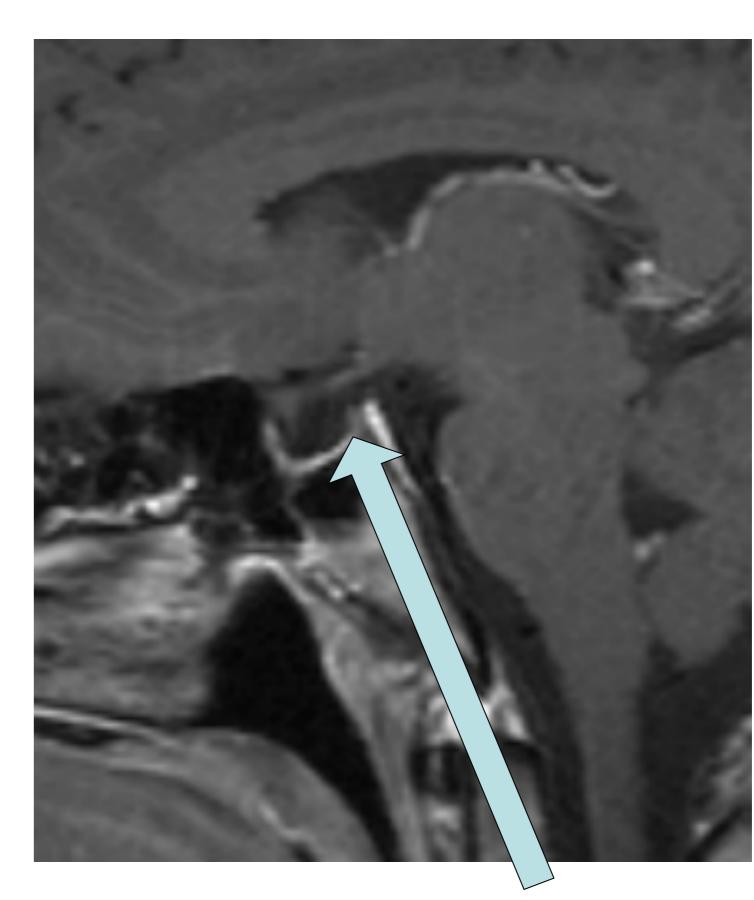

June 2009 MRI demonstrating an empty sellar, normal pituitary infundibulum and hypothalamus

#### **Hypophysitis**

- Hypophysitis is a rare (Incidence 1 in 7-9 million) inflammation of the pituitary gland. There are four main histologic subtypes, (Lymphocytic, Granulomatous, Xanthomatous, Necrotizing and IgG4 Plasmacytic) each with their own variation of presentation and prognosis.
- LyH is the most common subtype (over 390 cases reported) characterised by diffuse infiltration of pituitary by B and T lymphocytes forming lymphoid follicles and distorting normal architecture which often occurs during pregnancy.
- LyH usually affects women in last month of pregnancy or in first two post-partum months. Clinical manifestations include headaches, visual deterioration and pituitary dysfunction.
- Shared antigens of placenta and pituitary suggested as causative
- Management includes observation, surgery or steroid treatment and replacement of the pituitary hormone deficits.

## Conclusion

- Documented cases of recurrent hypophysitis in women experiencing multiple pregnancies are extremely rare.
- Although, it has been suggested that a history of LyH in pregnancy does not increase the risk of developing LyH in subsequent ones, our case demonstrates the variable natural history of this condition.

#### References

- Faje A. Hypophysitis: Evaluation and Management. Clin Diabetes Endocrinol 2016; 2:15. doi:10.1186/s40842-016-0034-8
- O'Dwyer DT, Clifton V, Hall A, et al. Pituitary Autoantibodies in Lymphocytic Hypophysitis Target Both γ- and a-Enolase A Link with Pregnancy? Arch Physiol Biochem 2002;110:94–8. doi:10.1076/apab.110.1.94.897
- Caturegli P, Newschaffer C, Olivi A, et al. Autoimmune Hypophysitis. Endocr Rev 2005;26:599-614. doi:10.1210/er.2004-0011
- Honegger J, Buchfelder M, Schlaffer S, et al. Treatment of Primary Hypophysitis in Germany. J Clin Endocrinol Metab 2015;100:3460–9. doi:10.1210/jc.2015-2146 Khare S, Jagtap VS, Budyal SR, et al. Primary (autoimmune) hypophysitis: a single centre experience. Pituitary 2015;18:16–22. doi:10.1007/s11102-013-0550-9

Sinha D, Sinha A, Pirie AM. A case of recurrent lymphocytic hypophysitis in pregnancy. J Obstet Gynaecol (Lahore) 2006;26:255–6. doi:10.1080/01443610600555311





