Parathyroid adenoma, Pituitary Macroadenoma and Hypergastrinaemia in a patient with negative genetic testing for Multiple Endocrine Neoplasia Type 1: a mere coincidence?

Dr. AR Arefin, Dr. C Hay.

email: rashadarefin@doctors.org.uk

University Hospitals of Morecambe Bay NHS Foundation Trust, Cumbria, United Kingdom. Cumbria Partnership NHS Foundations Trust, Cumbria, United Kingdom. University Hospitals MHS of Morecambe Bay NHS Foundation Trust



<u>Aims</u>

- To highlight the main tumour types associated with MEN1 and the lesser associated tumour types.
- 2. To highlight the different criteria for the diagnosis of MEN1.

Associated tumours Primary Manifestations Parathyroid adenoma (90%) • Adrenal cortical tumour (40%) **Enteropancreatic tumours (30-70%)** Pheochromocytoma (<1%) - Gastrinoma (40%) Bronchopulmonary NET (2%) - Insulinoma (10%) Thymic NET (2%) - Non-functioning and PPoma (20-55%) Gastric NET (10%) - Glucagonoma (<1%) Lipomas (10%) - VIPoma (<1%) Angiofibromas (85%) Collagenomas (70%) Pituitary adenoma (30-40%) Meningiomas (8%) - Prolactinoma (20%)

3. To address the concept of MEN1 phenocopies.

- Prolactinoma (20%) - Somatotropinoma (10%) - Corticotropinoma (<5%)

Table 1⁹: MEN1 associated tumours

- Non-functioning (<5%)

PPoma = Pancreatic polypeptide secreting tumour; VIPoma = Vasoactive intestinal peptide secreting tumour; NET = Neuroendocrine tumour

Introduction

- Multiple Endocrine Neoplasia Type 1 (MEN1) is a rare, autosomal dominant condition with an estimated prevalence of 1-10/100,000.
- MEN1 is inherited through mutation of the MEN1 gene located on chromosome 11q13.
- MEN1 involves tumour development in two or more endocrine glands associated with the syndrome, in a single patient (see Table 1)¹⁻³.

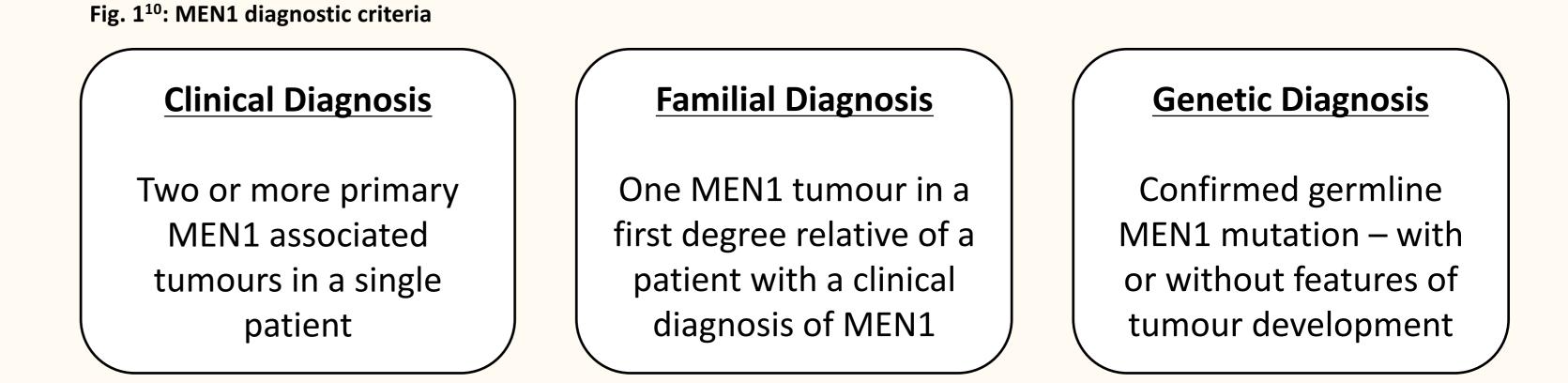

Case Report

- A 56 year old lady presented to the endocrinology clinic following an incidental finding of hypercalcaemia (see Figure 2). She was normally fit and well, on no
 regular medication and had no significant family history.
- Primary hyperparathyroidism was diagnosed. A solitary parathyroid adenoma was identified through parathyroid MIBI Scan. Renal calculi were present on US imaging.
- Her hypercalcaemia progressed and sequelae of uncontrolled hypercalcaemia developed, requiring surgical intervention.
- Unrelated investigation for suspected TIA identified a pituitary mass. MRI imaging revealed an intrasellar pituitary mass. Pituitary function tests confirmed a nonfunctioning pituitary macroadenoma (see Figure 2).
- Presence of two primary MEN1 tumours required further investigation for the syndrome.
- Fasting gut peptide profile showed raised gastrin levels. She denied use of proton pump inhibitors and had no symptoms of hypergastrinaemia. An MRI pancreas and subsequent octreotide scan failed to locate gastrinomas. Genetic analysis did not identify a germline mutation of the MEN1 gene.

Fig. 2: Investigation results

Initial presentation	Incidental finding on A+E presentation for ?TIA	<u>1 tumour types</u>
Asymptomatic hypercalcaemia: Ca ²⁺ = 2.77 mmol/L; PTH = 11.9 pmol/L 24h urinary Ca ²⁺ = 7.5 mmol/24h (1-7.5) USS neck and parathyroid MIBI = 27 x 12 x 10mm parathyroid adenoma US renal tract = 9.4 x 8mm calculus in right kidney Renal Profile = normal DEXA scan = normal	CT head = expansile mass originating from pituitary gland MRI Brain = 16 x 12 x 10mm intrasellar mas polypeptide	tostatin VIP Chromogranin A
		pmol/ <4 pmol/L 25 pmol/L -50) (0-30) (0-60)
	30 m = 597 nmol/L (0-165) pmol/L MRI Pancreas + Octreotide sca	an = no focal lesion
Diagnosis = Primary hyperparathyroidism	Diagnosis = Non-functioning pituitary macroadenoma Diagnosis = Hypergastrinaemia of unknown cause	

Discussion

- This case highlights an uncommon presentation, where two primary MEN1 tumours exist in addition to hypergastrinaemia of unknown cause. Genetic testing did
 not identify the MEN1 mutation, suggesting she may be a MEN1 phenocopy.
- MEN1 can occur through familial inheritance or occur sporadically, where there is no family history of MEN1. Diagnosis is achieved by meeting one of three
 criteria: clinical, familial or genetic¹ (see Figure 1).
- Between 5-30% of patients with clinical MEN1 do not harbour the MEN1 mutation (phenocopies)⁴⁻⁸. The MEN1 mutation negative patients were found to have a higher age of MEN1 diagnosis, age related penetrance of the first tumour and better overall survival compared to MEN1 mutation positive cases².
- There are suggestions that MEN1 phenocopies have a MEN1 mimicking syndrome, where mutations exist outside of the MEN1 coding region^{4,7,8}.
- Screening MEN1 phenocopies can be challenging. Clinically diagnosed MEN1 patients receive annual biochemical and radiological investigation, which are
 extended to first degree relatives. This monitoring has a cost burden and can cause considerable anxiety. Consensus guidelines support annual screening for
 relatives of MEN1 phenocopies, however its clinical value remains up for debate^{1,2}.

Conclusion

This case highlights an unusual history of suspected MEN1. The patient qualifies for diagnosis of MEN1 on clinical grounds, although the negative finding for MEN1 gene testing could suggest that this patient is a MEN1 phenocopy. Existence of phenocopies posed challenges in reaching a diagnosis and providing screening for for family members. MEN1 phenocopies may have a milder clinical course than MEN1 mutation positive patients, but this area requires further study.

. Thakker RV, Newey PJ, Walls GV, Bilezikian J, Dralle H, Ebeling PR, et al. Clinical practice guidelines for multiple endocrine neoplasia type 1 (MEN1). <i>J Clin Endocrinol Metab</i> . 2012;97(9):2990-3011. .de Laat JM, van der Luijt RB, Pieterman CR, Oostveen MP, Hermus AR, Dekkers OM, et al. MEN1 redefined, a clinical comparison of mutation-positive and mutation- egative patients. <i>BMC Med</i> . 2016;14(1):182. .Thakker RV. Multiple Endocrine Neoplasia Type 1. In: De Groot L, Jameson J, editors. Endocrinology. 6th ed. Philadelphia: Elsevier; 2010. p. 2719-471. .Lemos MC, Thakker RV. Multiple endocrine neoplasia type 1 (MEN1): analysis of 1336 mutations reported in the first decade following identification of the gene. <i>Jum Mutat</i> . 2008;29(1):22-32. .Georgitsi M, Raitila A, Karhu A, van der Luijt RB, Aalfs CM, Sane T, et al. Germline CDKN1B/p27Kip1 mutation in multiple endocrine neoplasia. <i>J Clin Endocrinol</i> <i>Aetab</i> . 2007;92(8):3321-5.	 6.Cebrian A, Ruiz-Llorente S, Cascon A, Pollan M, Diez JJ, Pico A, et al. Mutational and gross deletion study of the MEN1 gene and correlation with clinical features in Spanish patients. <i>J Med Genet</i>. 2003;40(5):e72. 7.Sakurai A, Suzuki S, Kosugi S, Okamoto T, Uchino S, Miya A, et al. Multiple endocrine neoplasia type 1 in Japan: establishment and analysis of a multicentre database. <i>Clin Endocrinol (Oxf)</i>. 2012;76(4):533-9. 8.Tham E, Grandell U, Lindgren E, Toss G, Skogseid B, Nordenskjold M. Clinical testing for mutations in the MEN1 gene in Sweden: a report on 200 unrelated cases. <i>J Cli Endocrinol Metab</i>. 2007;92(9):3389-95. 9.Thakker RV. Multiple endocrine neoplasiasyndromes of the twentieth century. <i>J Clin Endocrinol Metab</i>. 1998;83(8):2617-20. 10.Turner JJ, Christie PT, Pearce SH, Turnpenny PD, Thakker RV. Diagnostic challenges due to phenocopies: lessons from Multiple Endocrine Neoplasia type1 (MEN1). <i>Hum Mutat</i>. 2010;31(1):E1089-101

