

Accurancy of Fine —Needle AspirationBiopsy in Albanian experience



Ultrasound

Golemi E, Alimehmeti M, Ylli D, Husi G, Keri D, Nelaj E, Spahia E, Ylli A

Endocrinology, Diabetology and Metabolism DiseaseService, University of Medicine, Tirana, Albania

BACKGROUND

FNAB(Fine needle-aspiration biopsy) is the most accurate and cost-effective method for evaluating thyroid nodules. It is the gold standard in detecting thyroid cancer. The overall incidence of thyroid cancer is 9-13% in patients with thyroid nodule that are eligible for FNAB. If the sample taken is sufficient, a negative FNA-B response eliminates the carcinoma risk in 98-99% of cases.

OBJECTIVES

To access the role of FNAB in the early diagnosis of thyroid cancer in Albania. To evaluate the Echographic, FNAB and Biopsy data.

MATERIAL AND METHODS:

This is a retrospective study involving 65 patients with thyroid cancer from 2008-2015. All patient performed FNAB under ultrasonography, before surgery. Age, gender, ultrasound characteristics, FNAB and post-surgery biopsy were studied.

In this study were involved 65 patients. Spread in percentage.

- 1. Ca Papillary 42 (65%)
- 2. Ca Folliculary 14 (22%)
- 3. Ca Medullary 7 (11%)
- 4. Ca Anaplastic

By %

Papillary
Follicular
Medullary
Anaplastic

The study showed that papillar carcinoma was the most frecuent, three times more ofen than folicular carcinoma.

Less frecuent is anaplastic carcinoma.

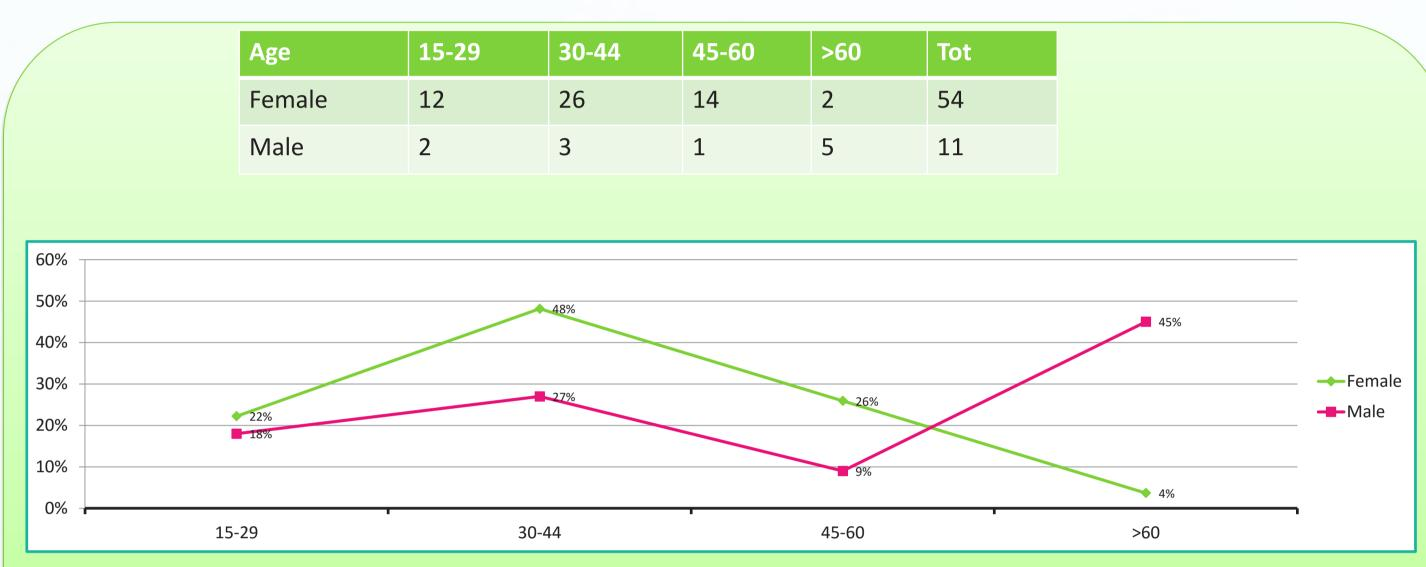

Thyroid cancer afects more wamen of age 30-44 and in males is more ofen from the age of 60.

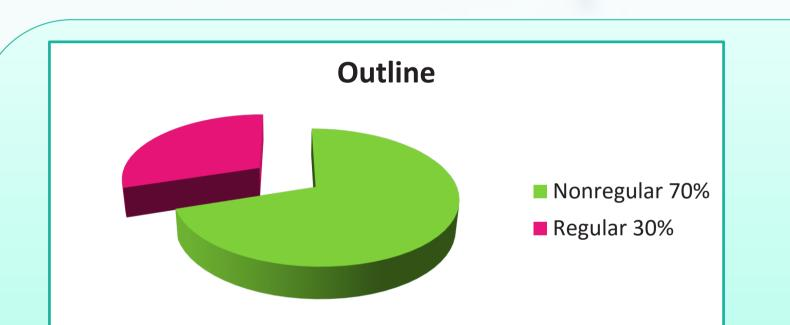

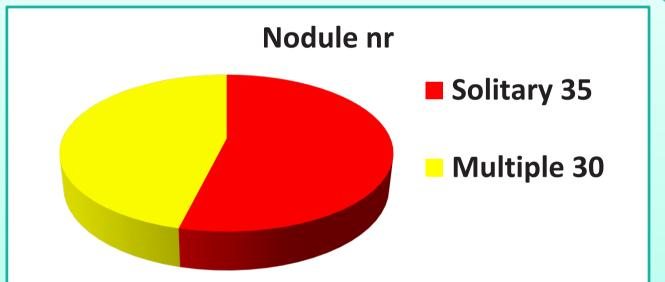

From 65 patient 35 had multinodular goiter and 30 had nodular goiter, showing that the number of nodul isnt important.

Nodul with Irregular borderes are at high risk for carcinoma.

(3%)

	Solitary	Multiple
Ca Papillar	19	23
Ca Follicular	10	4
Ca Medulary	5	2
Ca Anaplastic	1	1

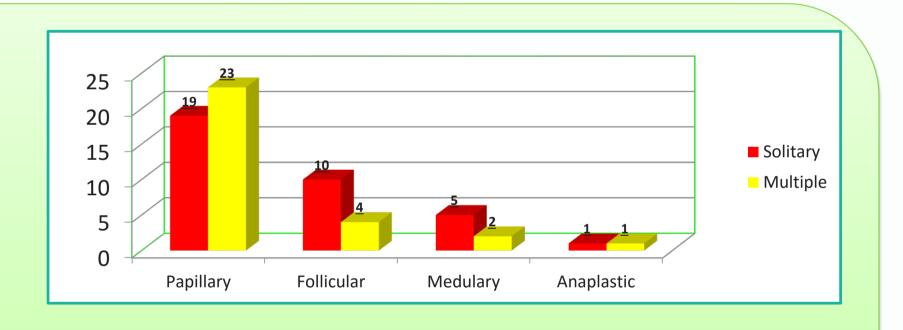

The study showed that papillary Ca is more common in SMN. Follicular & Medular ca are more common in nodular goiter.

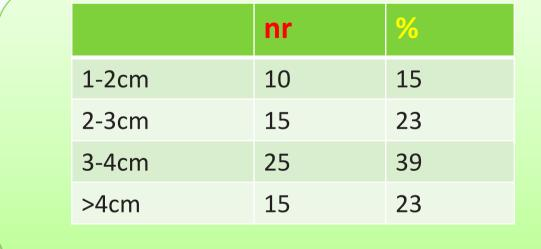

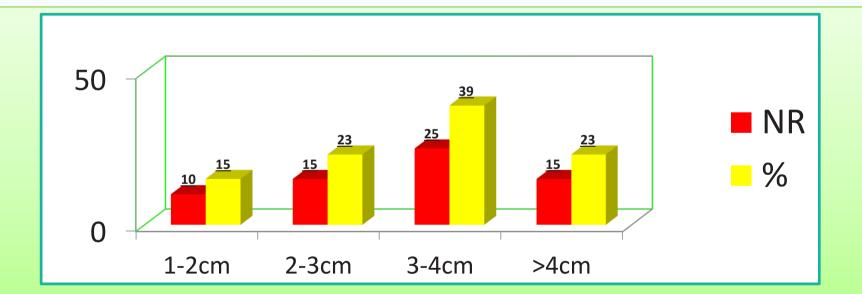

The study showed that Thyroid Ca is more common in 3-4cm nodules.

RESULTS

FNAB results: 42% was positive, 35% was indeterminate and 23% was negative. The study revealed that 15 of 65 patients with thyroid cancer had a negative response to cytoponction. In cases with negative FNAB, post surgery biopsy revealed 13 cases with papillary carcinoma, 2 cases with follicular carcinoma, no cases with anaplastic or medullar carcinoma.

	Pozitiv	Suspicious	Negativ
FNA	42%	35%	23%
NR	27	23	15

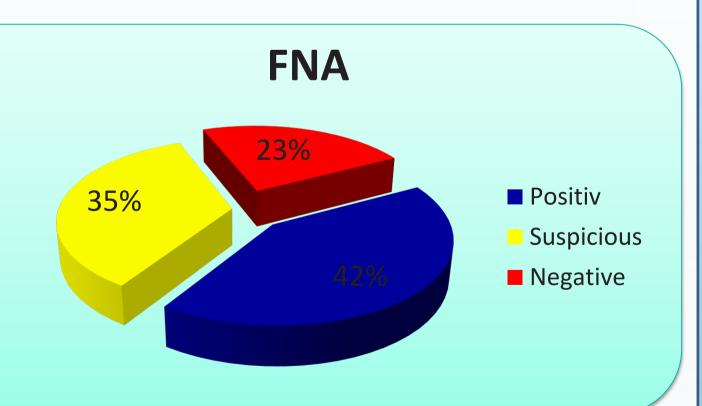

CONCLUSION

The study showed that, suspicious or positive cytology should be eveluated for surgery. According to our results, since a negative FNAB response does not exclude the possibility of cancer, an attentive evaluation of the FNAB result and ultrasound pattern in very important before a pre operatory diagnosis.

REFERENCES

- HAEJ¹, Baek JH, Lee JH, Song DE, Kim JK, Shong YK, Hong SJ. Thyroid 2013 Jun;23(6):703-8. doi: 10.1089/thy.2012.0426. Epub 2013 May 28 Nodules and Differentiated Thyroid CancerSonographically suspicious thyroid nodules with initially benign cytologic results: the role of a core needle biopsy.
- Mofid AR¹, Yazdani T, Shahrzad M, Seyedalinaghi S, Zandieh S.Role of fine-needle aspiration in the management of thyroid nodules. Saudi Med 2009 Apr;30(4):515-8.
- Thyroid ©2015 American Thyroid Association DOI: 10.1089/thy.2015.0020 2015 American Thyroid Association Management Guidelines for Adult Patients with Thyroid

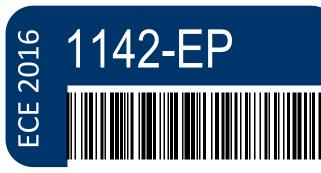

Thyroid Cancer Ersida Golemi





